



NEET PG 2025

**Dermatology Previous
Year Questions with
Solutions**

TUTORIALS

[Click Here to Explore More Dermatology PYQs](#)

Question 1**Clinical Question**

A 20-year-old presented with a non-progressive hypopigmented skin lesion that has been present since birth. It shows white accentuation under Wood's lamp examination, and diascopy is inconclusive. What is the most likely diagnosis?

Options:

- A) Vitiligo
- B) Nevus depigmentosus
- C) Nevus anaemicus
- D) Indeterminate leprosy

Correct Answer: B) Nevus depigmentosus

Question 2**Non-Clinical Question**

An image shows the characteristic skin findings of phrynoderma, described as plugged keratotic papules. Which of the following should be done next?

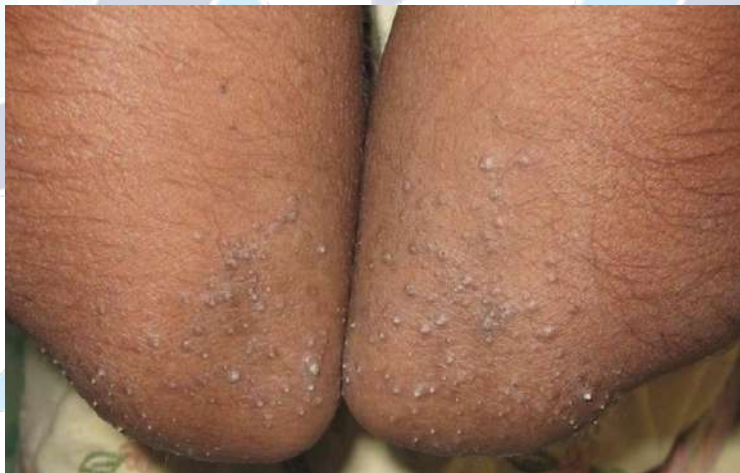

**Options:**

- A) Ocular examination
- B) Vitamin D3 status
- C) Deep tendon reflexes
- D) Vitamin B12 status

Correct Answer: A) Ocular examination

Question 3

Clinical Question

A patient presents with a plaque on the face with central clearing and atrophy, and his chest X-ray demonstrates apical calcification. Which of the following can be used for the diagnosis of the underlying condition?



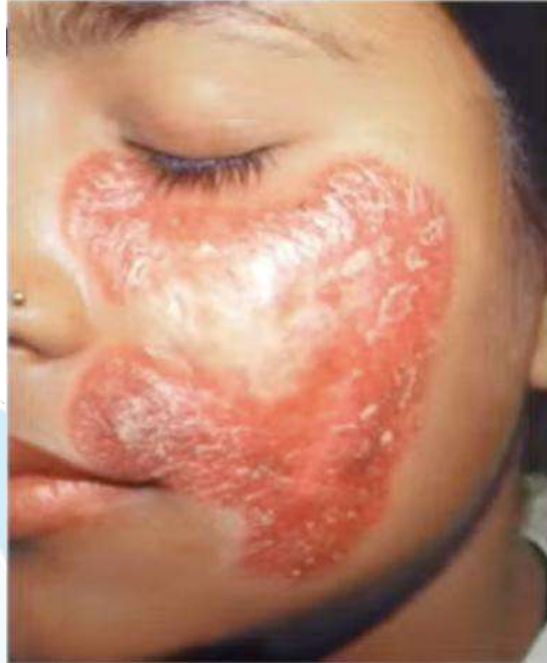

Options:

- A) PCR
- B) Mantoux test
- C) Slit skin smear test
- D) Probe test

Correct Answer: A) PCR

For more PYQs – Sign up on the DocTutorials App Now!

Website: <https://www.doctutorials.com/plans>

Play store: <https://zcu.io/3jPK>

App store: <https://apple.co/2Zmm9jr>

[Click Here to Explore More Dermatology PYQs](#)